

Diffuse Unilateral Subacute Neuroretinitis Caused by *Ancylostoma* Hookworm

Sven Poppert, Martin Heideking, Hansjürgen Agostini, Moritz Fritzenwanker, Nicole Wüppenhorst, Birgit Muntau, Philipp Henneke, Winfried Kern, Jürgen Krücken, Bernd Junker, Markus Hufnagel

Author affiliations: University Medical Center, Hamburg-Eppendorf, Hamburg (S. Poppert); Justus-Liebig-University Giessen Institute for Medical Microbiology, Giessen, Germany (S. Poppert, M. Fritzenwanker); Bernhard Nocht Institute for Tropical Medicine, Hamburg, Germany (S. Poppert, B. Muntau); University Hospital Tübingen Children's Hospital, Tübingen, Germany (M. Heideking); University Medical Center Freiburg Center of Pediatrics and Adolescent Medicine, Freiburg, Germany (M. Heideking, P. Henneke, M. Hufnagel); University Medical Center Freiburg Eye Center, Freiburg (H. Agostini, B. Junker); Institute for Hygiene and Environment, Hamburg (N. Wüppenhorst); University Medical Center Freiburg Department of Gastroenterology, Hepatology, Endocrinology, and Infectious Diseases, Freiburg (W. Kern); Institute for Parasitology and Tropical Veterinary Medicine, Freie Universität Berlin, Berlin, Germany (J. Krücken); Hannover Medical School, Eye Clinic, Hannover, Germany (B. Junker)

DOI: <http://dx.doi.org/10.3201/eid2302.142064>

Diffuse unilateral subacute neuroretinitis is an ocular infectious disease caused by several distinct nematodes. Definite identification of the involved nematodes is rarely achieved. We report on the molecular-based genetic identification of an *Ancylostoma ceylanicum* hookworm implicated in a case of diffuse unilateral subacute neuroretinitis in a child.

Diffuse unilateral subacute neuroretinitis (DUSN) is an ocular infectious disease caused by migrating larvae of nematodes. Patients typically have vitritis, papillitis, and gray-white retinal lesions (1,2). DUSN primarily occurs in the United States, the Caribbean, and South America, although several cases also have been reported in Europe, Africa, India, and China (2). Several nematodes can induce DUSN, in particular *Ancylostoma* spp., *Baylisascaris procyonis*, and *Toxocara canis* (3), but the actual cause remains unknown. Because the nematodes are only rarely surgically extracted from the eye, a definite identification is hardly ever achieved (3,4). Noninvasive laser therapy is the treatment of choice for DUSN because it leads to the death of the nematode, thereby stopping the inflammatory process (1). Anthelmintic therapy with albendazole also

has been described as successful, albeit primarily in cases where a worm cannot be visualized in the patient's eye (5). Left untreated, DUSN can progress toward optic nerve atrophy and permanent vision loss.

In their larval form, hookworms infect their hosts by penetrating intact skin. The larvae circulate through the blood to the heart and then reach the lungs, before being coughed up and swallowed, thus entering the gastrointestinal tract. In the intestines, the larvae develop into adult worms and start to reproduce. This leads to the fecal shedding of eggs into the environment. *A. ceylanicum* is a zoonotic hookworm predominantly found in dogs and cats in Southeast Asia, India, and Australia (6). It is the only animal hookworm species known to cause patent intestinal infections in humans (6).

We report on a 10-year-old boy born in Columbia who had been living with his foster parents in Germany for the previous 6 years. He had acute loss of vision in his right eye. Ophthalmoscopy revealed retinal vasculitis, exudative retinal detachment, and proliferative vitreoretinopathy. Because of the retinal detachment, we performed a vitrectomy, during which a white worm of ≈ 10 mm in length was observed moving in the subretinal space (Figure). During surgical removal, the worm was completely destroyed.

We isolated DNA from the intraoperative rinsing fluid and applied previously described PCR assays to target the mitochondrial 12S rRNA, Cox1, and intergenic transcribed spacer 1 and 2 of various nematodes (7–9). We then sequenced the PCR products obtained. Phylogenetic analysis with the intergenic transcribed spacer 1 and 2 sequences (GenBank accession no. KM066110.1) identified the worm as *A. ceylanicum* (online Technical Appendix, <https://wwwnc.cdc.gov/EID/article/23/1/14-2064-Techapp1.pdf>). A blastn search (<https://blast.ncbi.nlm.nih.gov>) with the Cox1 sequence (GenBank accession no. KM066109.1) showed 99% and 87% identity with *A.*

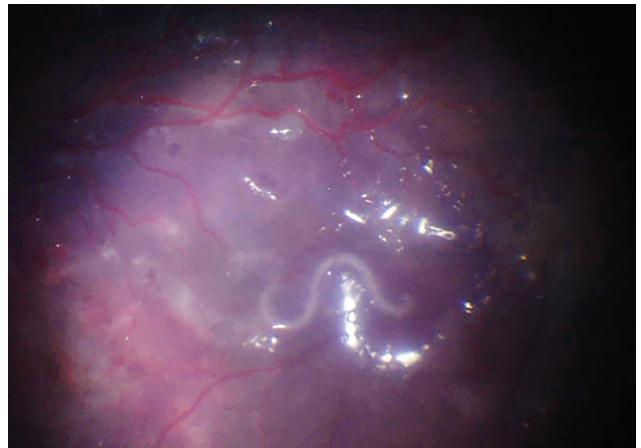

Figure. Intraoperative fundus image depicting a migrating hookworm (*Ancylostoma ceylanicum*) ≈ 10 mm in length in the subretinal space of the eye of 10-year-old patient in Germany.

ceylanicum and *A. caninum*, respectively. The 12S rRNA sequence (GenBank accession no. KM066111.1) for *A. ceylanicum* revealed 94% and 92% identity to *A. caninum* and *A. duodenale*, respectively.

Additional diagnostic results included negative serum antibody tests for the parasites *Fasciola hepatica*, *Strongyloides* spp., *Trichinella* spp., and *Taenia solium*; negative blood samples for filariasis; and 3 negative stool samples for intestinal helminths. An ELISA result for serum antibodies to the helminth *Toxocara canis* (DRG, Marburg, Germany) was weakly positive, whereas the confirmatory immunoblot test result (Lobio Diagnostics, Lyon, France) was negative.

In addition to performing a vitrectomy, retinotomy, and implantation of silicon oil, we started the patient on antiinflammatory therapy with oral prednisone. Referring to the treatment recommendation of a case series (5) and ensuring that no additional worm could survive, we administered a 30-day course of anthelmintic therapy with albendazole, even though no signs of additional organ manifestation or blood eosinophilia were observed. Unfortunately, a permanent loss of visual acuity to 0.05 could not be averted.

DUSN is an inflammatory eye disease caused by migrating nematode larvae. Because of the surgical intervention necessary in the case we describe, we were able to amplify and determine DNA sequences of the hookworm *A. ceylanicum*. The finding of a hookworm in DUSN seems plausible because *Ancylostoma* spp. nematodes have been repeatedly proposed as an etiologic agent in DUSN (1,3,4).

The source and time of infection in our patient remains unclear. After the patient's adoption and his move from Columbia to Germany at 4 years of age, the patient and his adoptive family spent vacations in Spain but never traveled outside Europe. We do not know whether the infection was acquired in Columbia or Spain and subsequently survived (e.g., in a hypobiotic state) or whether the infection was acquired in Germany. Although the definitive source and time of infection cannot be confirmed, molecular methods nevertheless unquestionably identified the species *A. ceylanicum*.

In this case, we obtained a positive ELISA result for *Toxocara canis*, another helminth implicated in DUSN (3). Because the confirmatory immunoblot test was negative, we assume the ELISA result to most likely have been caused by unspecific cross-reactions. In the past,

tests based on serologic testing alone might have falsely attributed nematodes to DUSN. In future cases of exudative retinal detachment caused by DUSN, intraoperative material should be used for molecular studies to identify the responsible nematode.

Dr. Poppert is a medical microbiologist and is currently working as attending physician at the Department of Infectious Diseases at the University Medical Center, Hamburg-Eppendorf, Germany. His main field of research is the development and application of molecular tests for the detection of human pathogens.

References

- Garcia CA, Sabrosa NA, Gomes AB, Segundo PS, Garcia Filho CA, Sabrosa AS. Diffuse unilateral subacute neuroretinitis—DUSN. *Int Ophthalmol Clin*. 2008;48:119–29. [10.1097/IIO.0b013e31817d9a2a](https://doi.org/10.1097/IIO.0b013e31817d9a2a) <http://dx.doi.org/10.1097/IIO.0b013e31817d9a2a>
- de Amorim Garcia Filho CA, Gomes AH, de A Garcia Soares AC, de Amorim Garcia CA. Clinical features of 121 patients with diffuse unilateral subacute neuroretinitis. *Am J Ophthalmol*. 2012;153:743–9. <http://dx.doi.org/10.1016/j.ajo.2011.09.015>
- Arevalo JF, Garcia RA, Tata LS, de Amorim Garcia CA, Orefice F, Curi ALL, et al. Diffuse unilateral subacute neuroretinitis (DUSN). In: Arevalo JF, editor. *Retinal and choroidal manifestation of selected systemic diseases*. New York: Springer Science + Business Media; 2013. p. 23–35.
- Otranto D, Eberhard ML. Zoonotic helminths affecting the human eye. *Parasit Vectors*. 2011;4:41. <http://dx.doi.org/10.1186/1756-3305-4-41>
- Souza EC, Casella AM, Nakashima Y, Monteiro ML. Clinical features and outcomes of patients with diffuse unilateral subacute neuroretinitis treated with oral albendazole. *Am J Ophthalmol*. 2005;140:437–45. <http://dx.doi.org/10.1016/j.ajo.2005.03.065>
- Carroll SM, Grove DI. Experimental infection of humans with *Ancylostoma ceylanicum*: clinical, parasitological, haematological and immunological findings. *Trop Geogr Med*. 1986;38:38–45.
- Casiraghi M, Anderson TJ, Bandi C, Bazzocchi C, Genchi C. A phylogenetic analysis of filarial nematodes: comparison with the phylogeny of *Wolbachia* endosymbionts. *Parasitology*. 2001;122:93–103. <http://dx.doi.org/10.1017/S003118200007149>
- Bowles J, Blair D, McManus DP. Genetic variants within the genus *Echinococcus* identified by mitochondrial DNA sequencing. *Mol Biochem Parasitol*. 1992;54:165–73. [http://dx.doi.org/10.1016/0166-6851\(92\)90109-W](http://dx.doi.org/10.1016/0166-6851(92)90109-W)
- Gasser RB, Stevenson LA, Chilton NB, Nansen P, Bucknell DG, Beveridge I. Species markers for equine strongyles detected in intergenic rDNA by PCR-RFLP. *Mol Cell Probes*. 1996;10:371–8. <http://dx.doi.org/10.1006/mcpr.1996.0050>

Address for correspondence: Markus Hufnagel, Center for Pediatrics and Adolescent Medicine, Freiburg University Medical Center, Mathildenstr. 1, Freiburg 79106, Germany; email: markus.hufnagel@uniklinik-freiburg.de

Diffuse Unilateral Subacute Neuroretinitis Caused by *Ancylostoma* Hookworm

Technical Appendix



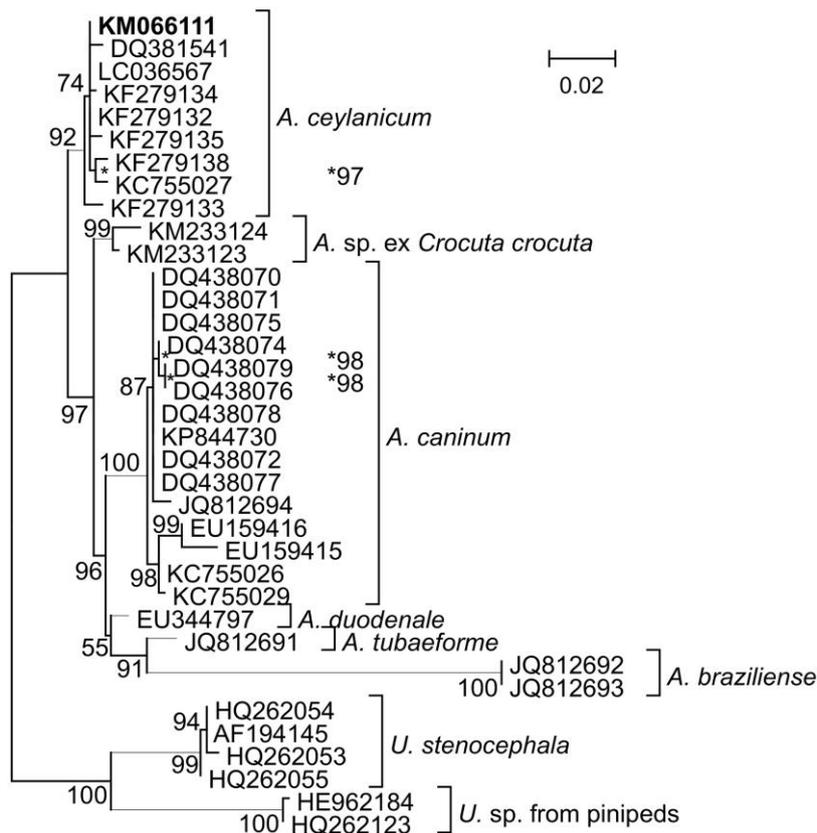

Technical Appendix Figure. All intergenic transcribed spacer 1 and 2 sequences (GenBank accession no. KM066110.1) from *Ancylostoma* spp. and a few *Uncinaria* spp. as outgroup were aligned separately by using MAFFT (<http://mafft.cbrc.jp/alignment/software>) with the Q-INS-I to consider RNA secondary structure. The phylogram was calculated by using PhyML3.1 (1) and applying a GTR+I+F+G model with 25 substitution rate categories based on the concatenated alignments. Branch support was obtained by using a Bayesian transformation of the approximate-likelihood-ratio test. Sequences are represented by GenBank accession numbers, and the specimen found in the present study is shown in bold type.

Reference

1. Guindon S, Dufayard JF, Lefort V, Anisimova M, Hordijk W, Gascuel O. New algorithms and methods to estimate maximum-likelihood phylogenies: assessing the performance of PhyML 3.0. *Syst Biol.* 2010;59:307–21. [PubMed <http://dx.doi.org/10.1093/sysbio/syq010>](http://dx.doi.org/10.1093/sysbio/syq010)